Head & Face Medicine



Case report Open Access

Ewing sarcoma of the mandible mimicking an odontogenic abscess – a case report

Martin Gosau¹, Daniel Baumhoer², Stefan Ihrler³, Johannes Kleinheinz*⁴ and Oliver Driemel¹

Address: ¹Department of Cranio-Maxillo-Facial Surgery, University of Regensburg, Germany, ²Institute of Pathology, University of Basel, Switzerland, ³Institute of Pathology, University of Munich, Germany and ⁴Department of Cranio-Maxillo-Facial Surgery, University of Münster, Germany

E-mail: Martin Gosau - martin.gosau@klinik.uni-regensburg.de; Daniel Baumhoer - dbaumhoer@mac.com; Stefan Ihrler - Stephan.Ihrler@lrz.uni-muenchen.de; Johannes Kleinheinz* - Johannes.Kleinheinz@ukmuenster.de; Oliver Driemel - oliver.driemel@klinik.uni-regensburg.de;

*Corresponding author

Published: 05 November 2008

Head & Face Medicine 2008, 4:24 doi: 10.1186/1746-160X-4-24

This article is available from: http://www.head-face-med.com/content/4/1/24

© 2008 Gosau et al; licensee BioMed Central Ltd.

This is an Open Access article distributed under the terms of the Creative Commons Attribution License (http://creativecommons.org/licenses/by/2.0), which permits unrestricted use, distribution, and reproduction in any medium, provided the original work is properly cited.

Abstract

Ewing sarcoma (ES) of the mandible is rare and can be mistaken for inflammation of dental origin. We present a 24-year old male patient which underwent radical tumour surgery and primary reconstruction with a microvascular osteoseptocutaneous free fibular flap as well as postoperative adjuvant chemotherapy. Incomplete osseous tumour resection required a second intervention. This case report recapitulates the clinical and histopathological findings in oral ES, demonstrates its sometimes difficult diagnosis and discusses the (dis-)advantages of primary osseous reconstruction in ablative tumour surgery.

Introduction

Primary malignant tumours of the jaws are rare and especially the diagnosis and treatment of Ewing sarcoma (ES) (ICD-0 code 9260/3) can be challenging. Less than 3% of all ES originate in the maxillofacial region, usually involving the mandible [1, 2]. 90% occur in the first three decades of life and males are more often affected than females (male:female = 3:2) [1, 3]. Clinical symptoms such as swelling, pain and sensory disturbances are rather unspecific and can sometimes be misleading.

The following case-report is presented to recapitulate the clinical and histopathological findings in oral ES, demonstrate its sometimes difficult diagnosis and discuss the (dis-) advantages of primary osseous reconstruction in ablative tumour surgery.

Clinical history

Received: 15 August 2008

Accepted: 5 November 2008

Four weeks before admission a 24-year-old man noticed a swelling in the right floor of the mouth. Assuming that the tumour was an acute dental abscess the attending dentist incised the tumour and prescribed antibiotics. A temporary decline of the symptoms was noted and root channel treatment, root amputation and splinting of the teeth 43 – 45 due to negative sensibility and loosening was performed. However, the pathologic process of the right mandible enlarged constantly and the patient was referred to our department three weeks after initial treatment.

On admission the patient was in good general condition. Body temperature was normal, blood examination showed elevated CRP (7.92 mg/l) and regular leucocyte count (8.71/nl). Physical examination revealed an

asymmetric swelling of the right mandible with inconspicuous overlaying mucosa and skin (fig. 1, 2). The tumour was solid, slightly painful, well-circumscribed and measured 7 cm in diameter. Hypaesthesia was evident in the right lower lip. The teeth 32–46 were loosened and showed negative sensibility. A panoramic radiograph taken two weeks before by the attending dentist showed a diffuse radiolucency with ill-defined borders located in the right mandibular corpus (fig. 3). Additional CT-, MRI- and PET-scans confirmed the osteolytic mass with extensive soft tissue infiltration but without evidence of metastatic disease (fig. 4, 5, 6).

Incisional biopsy identified ES (grading according to FNCLCC: grade 3; diagnosis confirmed by Prof. Leuschner, sarcoma reference centre, Kiel and Prof. Jundt, bone tumour reference centre, Basel). Histologically, the tumour was composed of uniform small round cells

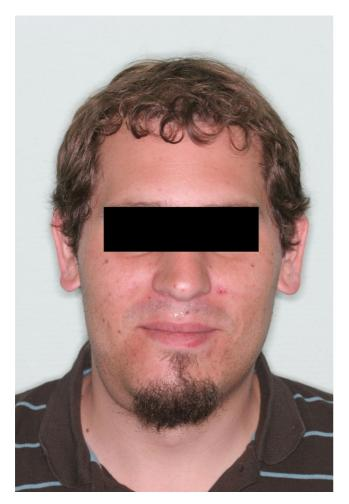

Figure I Photograph at initial examination showing a submanibular swelling on the right side.

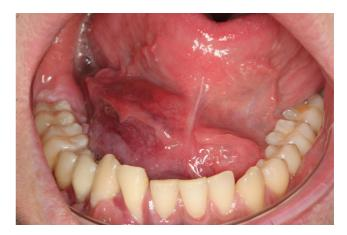

Figure 2 Intraoral photograph taken at initial examination showing the tumour mass coming from the mandible and infiltrating the gingiva as well as the floor of the mouth.

with indistinct cytoplasm and round nuclei with finely dispersed chromatin (fig. 7a, b). Lack of reticulin fibres (fig. 7c), high proliferations index (fig. 7d) and strong immunoreactivity against CD99 (fig. 7e) underlined the diagnosis of ES. Finally, the characteristic translocation (11;22)(q24;q12) was detected using Fluorescence in situ Hybridisation (fig. 7f).

The patient underwent radical tumour surgery with subtotal mandibulectomy and cervical lymph node dissection (Fig. 8). Reconstruction was performed using a microvascular osteoseptocutaneous fibular free flap. Tumour free soft tissue margins were confirmed intraoperatively. Histopathological examination of the

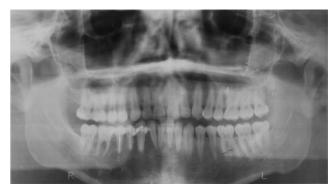

Figure 3
Panoramic radiograph, taken two weeks before presentation by the attending dentist, showing an osteolytic process in the right mandible and the teeth 43–45 after root channel treatment and root amputation.

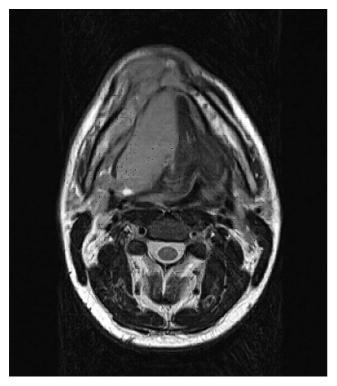

Figure 4
Axial MRI scan revealing a bone destroying mass of approximately 7 × 8 × 6 cm³ surrounding the mandible and massively infiltrating the soft tissue of the floor of the mouth and the tongue.

resected bone, however, showed infiltration of both mandibular resection margins necessitating re-excision. The bony defects were filled with free iliac crest grafts. Two weeks postoperatively the patient underwent chemotherapy according to a standardized study protocol (CWS-2002P-study).

Discussion

Swelling, pain, increased CRP, leukocytosis, and elevated temperature may be the first signs of oral ES, occurring also in odontogenic infections [4-6]. In the present case additional apical osteolysis, loss of sensibility and loosening of teeth resulted in root channel treatment, root amputation and splinting of the teeth 43 – 45 with delay of the diagnosis. Root amputation surgery due to large apical osteolytic lesions therefore always requires histopathological evaluation [7].

ES is a poorly differentiated neuroectodermal tumour with small, round and blue cells [5, 6]. More than 90% of cases show a characteristic translocation t(11;22) (q24;q12) resulting in the fusion of the EWS and FLI-1 genes (Fig. 7f). This gene rearrangement causes a

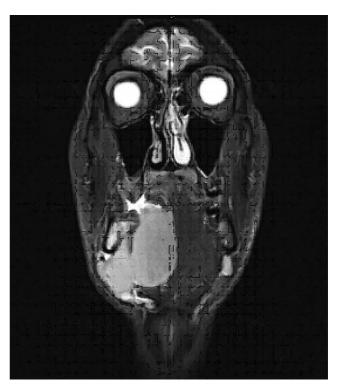

Figure 5
Coronal MRI scan revealing a bone destroying mass of approximately 7 × 8 × 6 cm³ surrounding the mandible and massively infiltrating the soft tissue of the floor of the mouth and the tongue.

fusion product which functions as an oncogenic aberrant transcription factor with structural variability and potentially prognostic impact [8]. Immunoreactivity against FLI-1 and CD 99 can help to confirm the diagnosis [6].

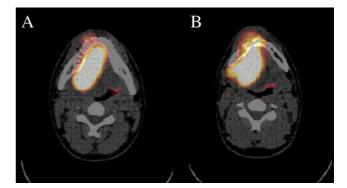

Figure 6
a, b: Radionuclid (FDG) enhancement in the right floor of the mouth expanding over the midline. No further enhancement in the whole body scan visible.

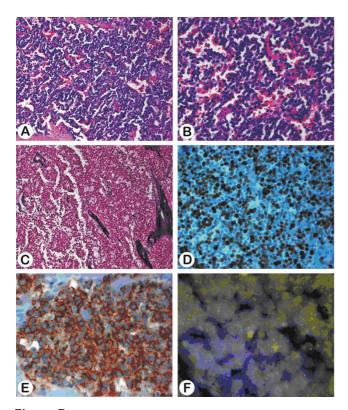

Figure 7 a-f: Sheets of uniform and densely packed small cells showing round nuclei with finely granular nuclear chromatin (Haematoxylin and Eosin, a 200×, b 400×) and lack of reticulin fibres (Novotny reticulin stain, c 400×). The proliferation index is high (approximately 80% of cells showing immunoreactivity against MIBI, d 400×) and tumour cells demonstrate strong positivity for CD99 (e 630×). FISH analysis using an EWSR1(22q12) dual colour break apart rearrangement probe demonstrates tumour cells with separate orange and green signals indicating t(11;22) (q24;q12) (f 630×).

Treatment of ES should include wide surgical resection and (neo-)adjuvant chemotherapy [6].

In the presented case a resection with intraoperative histological control of the soft tissue margins and primary reconstruction of the mandible with a microvascular fibular free flap was performed. On the one hand, immediate bony and soft tissue reconstruction plays a key role in minimizing the deformity created by tumour resection and preventing wound contraction and displacement of bony segments. The combination of ablative and reconstructive surgery within a single procedure reduces the overall treatment time and provides the best aesthetic and functional results [9, 10]. On the other hand it is not possible to control bone margins intraoperatively. Although wide resection based on MRI and CT scans were planned, residual tumour

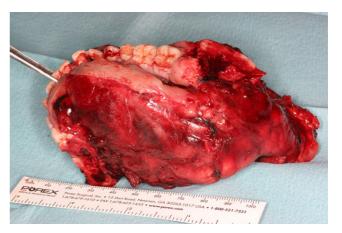

Figure 8 Mandibular resection specimen.

infiltrates were detected in both bony resections margins. Even if MRI scans are performed to assess intramedullar tumour extension, microscopic tumour infiltrates are impossible to detect radiologically [11]. This raises the question whether the aesthetic and functional favourable primary reconstruction or the secondary reconstruction with better control of the bony tumour margins should be favoured.

Conclusion

Oral Ewing sarcoma is a rare tumour entity which can mimic odontogenic inflammation. If root amputation surgery is performed due to an extensive radiolucent lesion, histopathological evaluation should be mandatory. Primary bony reconstruction bears the risk of second intervention when dealing with ES in the mandible.

Consent

Written informed consent was obtained from the patient for publication of this case report and accompanying images. A copy of the written consent is available for review by the Editor-in-Chief of this journal.

Competing interests

The authors declare that they have no competing interests.

Authors' contributions

GM and DO analysed the case, operated the patient, reviewed all patient data and drafted the manuscript. BD carried out the histological analysis wrote the histological part of the paper and contributed to the writing of the final version. IS and KJ were involved in revising the article. All authors reviewed the paper for content and contributed to the writing of the manuscript. All authors approved the final report.

References

- Talesh KT, Motamedi MHK and Jeihounian M: Ewing's sarcoma of the mandibular condyle: Report of a case. J Oral Maxillofac Surg 2003, 61:1216–1219.
- Bernstein M, Kovar H, Paulussen M, Randall RF, Schuck A, Teot LA and Juergens H: Ewing's sarcoma family of tumors: current management. Oncologist 2006, 11:503-519.
- Ushigome S, Machinami R and Sorensen PH: Ewing sarcomal Primitive neuroectodermal tumour (PNET). World Health Organization Classification of Tumours: Pathology and Genetics, Tumours of Soft Tissue and Bone IARC Press, Lyon: Fletcher CDM, Unni KK, Mertens F 2002, 298–300.
- Fonseca AS, Mezzalira R, Crespo AN, Bortoleto AE and Paschoal JR: Ewing's sarcoma of the head and neck. Sao Paulo Med J 2000, 118:198–200.
- Dorfmann HD, Czerniak B and Kotz R: WHO classification of tumours of bone: Introduction. World Health Organization Classification of Tumours: Pathology and Genetics, Tumours of Soft Tissue and Bone IARC Press, Lyon, France: Fletcher CDM, Unni KK, Mertens F 2002, 227–232.
- Solomon LW, Frustino JL, Loree TR, Brecher ML, Alberico RA and Sullivan M: Ewing sarcoma of the mandibular condyle: multidisciplinary management optimizes outcome. Head Neck 2008, 30:405–410.
- Kunkel M, Allroggen S, Appel C, Bargholz C, Biffar R, Boehme P, Engel P, Esser W, Fedderwitz J, Frank M, Georgi M, Heurich T, Kopp I, Kreusser B, Reichert TE, Sanner F, Singer R, Staehle HJ, Terheyden H, Wagner W, Wahl G, Weingart D, Werkmeister R and Hülsmann M: Leitlinie Wurzelspitzenresektion. Mund Kiefer Gesichtschir 2007, 11:251–257.
- Schultze-Mosgau S, Thorwarth M, Wehrhahn F, Holter W, Stachel KD, Grabenbauer G, Amann K and Beck JD: Ewing sarcoma of the mandible in a child: interdisciplinary treatment concepts and surgical reconstruction. J Craniofac Surg 2005, 16:1140-1146.
- Hölzle F, Kesting MR, Hölzle G, Watola A, Loeffelbein DJ, Ervens J and Wolff KD: Clinical outcome and patient satisfaction after mandibular reconstruction with free fibular flaps. Int J Oral Maxillofac Surg 2007, 36:802–806.
- Maxillofac Surg 2007, 36:802–806.
 Troulis MJ, Williams WB and Kaban LB: Staged protocaol for resection, skeletal reconstruction, and oral rehabilitation of children with jaw tumours. J Oral Maxillofac Surg 2004, 62:335–343.
- Lopes SL, Almeida SM, Costa AL, Zanardi VA and Cendes F: Imaging findings of Ewing's sarcoma in the mandible. J Oral Sci 2007, 49:167–171.

Publish with **Bio Med Central** and every scientist can read your work free of charge

"BioMed Central will be the most significant development for disseminating the results of biomedical research in our lifetime."

Sir Paul Nurse, Cancer Research UK

Your research papers will be:

- available free of charge to the entire biomedical community
- peer reviewed and published immediately upon acceptance
- cited in PubMed and archived on PubMed Central
- yours you keep the copyright

Submit your manuscript here: http://www.biomedcentral.com/info/publishing_adv.asp

